

# Molecular Detection of *Diphyllobothrium nihonkaiense* in Humans, China

Shaohong Chen,<sup>1</sup> Lin Ai, Yongnian Zhang,  
Jiaxu Chen, Weizhe Zhang,<sup>1</sup> Yihong Li,  
Maki Muto,<sup>1</sup> Yasuyuki Morishima,  
Hiromu Sugiyama, Xuenian Xu,<sup>1</sup> Xiaonong Zhou,<sup>1</sup>  
and Hiroshi Yamasaki<sup>1</sup>

The cause of diphyllobothriosis in 5 persons in Harbin and Shanghai, China, during 2008–2011, initially attributed to the tapeworm *Diphyllobothrium latum*, was confirmed as *D. nihonkaiense* by using molecular analysis of expelled proglottids. The use of morphologic characteristics alone to identify this organism was inadequate and led to misidentification of the species.

**D**iphyllobothriosis is a fishborne cestodiasis caused by infection with adult tapeworms belonging to the genus *Diphyllobothrium* Cobbold, 1858 (1–5); the most frequent etiologic agents are *D. latum* and *D. nihonkaiense*. Humans are infected by ingesting raw or undercooked fish infected with larval plerocercoids. Adult tapeworms can grow to ≈2–10 m in length in the human small intestine (1–6). Despite the large size of the tapeworms, clinical symptoms can be absent or mild and include mild abdominal pain, watery diarrhea, and abdominal discomfort (3–7). *D. latum* infection can also cause vitamin B<sub>12</sub>-deficiency anemia (5).

Diphyllobothriosis caused by *D. nihonkaiense* has been extensively reported in Japan (3,4), but it has also occurred autochthonously in South Korea (8) and the Far Eastern Federal District of Russia (originally reported as *D. klebanovskii* infection [9]). Sporadic cases have been reported in Europe (6), North America (10), and New Zealand (7) in recent years.

In mainland China, 15 cases of diphyllobothriosis among humans have been reported since the first report in 1927 through 2012; the etiologic species was identified as

*D. latum* by morphologic characteristics (11–13; Table) and molecular markers (14,15). No cases of diphyllobothriosis had been reported in large cities such as Beijing and Shanghai during 1954–2007 (11). However, we confirm 4 cases of *D. nihonkaiense* infection in humans in Shanghai, previously identified as *D. latum* infection, during 2008–2011, as well as 1 case in the moderately populous city of Harbin in Heilongjiang Province.

## The Study

We examined 5 recent infections of humans with *Diphyllobothrium* spp. (Table, cases 12, 16–19) that occurred in China. Each case had been originally reported as a *D. latum* infection on the basis of morphologic identification only. Case 12 was reported in Harbin City, Heilongjiang Province, in 2009 (13). The 4 cases reported in Shanghai were diagnosed at the National Institute for Parasitic Diseases, Shanghai, on the basis of morphologic features of passed strobila. Case-patient 16 lived in Japan, but it was suggested that he acquired the tapeworm in Shanghai where he had frequently eaten raw salmon. Case-patient 17 was a 10-year-old girl from Japan. Whether she became infected in Shanghai or Japan was unclear because of lack of information. Case-patients 18 and 19 acquired the infection in Shanghai because they had never been abroad.

Because all patients in Shanghai had eaten raw salmon, we decided to re-examine how the causative *Diphyllobothrium* spp. were identified. *D. latum* infection is associated with consumption of freshwater fish such as perch (*Perca* spp.), not Pacific salmon (*Oncorhynchus keta*, *O. masou*) and Atlantic salmon (*Salmo salar*) in the Northern Hemisphere (1–5). To expand diagnostic parameters and clarify the point of misidentification, we re-identified *Diphyllobothrium* spp. by examining the tapeworms' morphologic features and using a molecular marker. In a sample from case-patient 12, only proglottids stained with acetic acid–carmine were available for testing by both methods (Figure 1, panel A). Proglottids obtained from 4 case-patients in Shanghai were preserved in either 10% formalin (case-patient 16) or 70% ethanol (case-patients 17–19) after collection (Table). Parts of the proglottids were embedded in paraffin, and sagittal sections were prepared for morphologic observation.

For molecular identification of the *Diphyllobothrium* spp., genomic DNA samples were extracted from specimens by using a DNeasy Blood & Tissue Kit (QIAGEN, Hilden, Germany). In specimens from case-patients 17–19, the mitochondrial cytochrome *c* oxidase subunit 1 gene (*cox1*, 1,566 bp) was amplified by PCR by using *Ex Taq* DNA polymerase (Takara Bio, Shiga, Japan) (7). In formalin-fixed samples of proglottids from case-patients 12

Author affiliations: Chinese Center for Disease Control and Prevention, Shanghai, China (S. Chen, L. Ai, Y. Zhang, J. Chen, X. Xu, X. Zhou); Harbin Medical University, Harbin, Heilongjiang Province, China (W. Zhang, Y. Li); and National Institute of Infectious Diseases, Tokyo, Japan (M. Muto, Y. Morishima, H. Sugiyama, H. Yamasaki)

DOI: <http://dx.doi.org/10.3201/eid2002.121889>

<sup>1</sup>These authors contributed equally to this article.

Table. Cases of infection with *Diphyllobothrium* species in humans reported in mainland China, 1927–2012\*

Case no.	Residence/place of eating fish, if different	Proglottids expelled	Suspected source of infection	Proglottid specimen fixative	Morphologic identification	Molecular identification	GenBank accession no. for <i>cox1</i> gene	Reference
1–4	Heilongjiang	NA	NA	NA	<i>D. latum</i>	NT	NA	(11)
5	Beijing	NA	NA	NA	<i>D. latum</i>	NT	NA	(11)
6	Shanghai	NA	NA	NA	<i>D. latum</i>	NT	NA	(11)
7	Beijing (returned from United States)	NA	NA	NA	<i>D. latum</i>	NT	NA	(11)
8	Guangzhou (returned from Argentina)	NA	NA	NA	<i>D. latum</i>	NT	NA	(11)
9	Heilongjiang	NA	Raw fish	NA	<i>D. latum</i>	NT	NA	(11)
10	Jilin	NA	Raw fish	NA	<i>D. latum</i>	NT	NA	(11)
11	Fujian (lived in Yokohama, Japan, until 1996)	2003 Jan	<i>Plecoglossus altivelis</i>	NA	<i>D. latum</i>	NT	NA	(12)
12	Heilongjiang	2009 Jan	Raw fish	10% formalin	<i>D. latum</i>	<i>D. nihonkaiense</i>	AB684625	(13) and this study
13	Heilongjiang	NA	Salmon	NA	<i>D. latum</i>	<i>D. latum</i>	NA	(14)
14	Jilin	NA	Salmon	NA	<i>D. latum</i>	<i>D. latum</i>	NA	(14)
15	Shanghai, 2008–2011/Japan, China	2011 Dec	Raw sea and freshwater fish	NA	<i>D. latum</i>	<i>D. latum</i>	NA	(15)
16	Shanghai/Japan (returned from Japan in June 2008; ate raw salmon in Shanghai)	2008 Oct	Raw salmon	10% formalin	<i>D. latum</i>	<i>D. nihonkaiense</i>	AB684624	This study
17	Shanghai	2011 Sep	Raw salmon	70% ethanol	<i>D. latum</i>	<i>D. nihonkaiense</i>	AB684621	This study
18	Shanghai. Ate raw salmon in April 2011	2011 Jun	Raw salmon	70% ethanol	<i>D. latum</i>	<i>D. nihonkaiense</i>	AB684622	This study
19	Shanghai. Ate raw salmon in 2011	2011 Jul	Raw salmon	70% ethanol	<i>D. latum</i>	<i>D. nihonkaiense</i>	AB684623	This study

\*Identification of *Diphyllobothrium* spp. was performed by morphologic identification alone in cases 1–11; organisms in each case were identified as *D. latum*. Cases 12–19 were assessed by morphologic and molecular identification; morphologic identification of all specimens was *D. latum*. Molecular identification varied from morphologic findings in 5 of 8 tested specimens. NA, not available; NT, not tested.

and 16, DNA degradation caused by the fixative meant that only shorter *cox1* fragments (249 bp, corresponding to sites 880–1128 of *cox1*) could be amplified successfully by PCR by using KOD FX DNA polymerase (Toyobo, Osaka, Japan). DNA sequencing of amplicons was performed with a 3100-*Advant* Genetic Analyzer or 3730 xl DNA Analyzer (Life Technologies, Foster City, CA, USA). Phylogenetic analysis was performed by the maximum likelihood method (MEGA 5.05, <http://megasoftware.net/mega.php>) and Bayesian inference (MrBayes version 3.1.2, <http://mr bayes.sourceforge.net/>). Clades were assessed by bootstrap resampling (1,000 replicates) and a posterior probability ( $10^6$  generations) for the maximum likelihood and Bayesian inference trees, respectively. *Diphyllobothrium* spp. isolated from case-patients 12 and 16 were identified on the basis of sequence identity (%) by performing a BLAST (<http://blast.ncbi.nlm.nih.gov/Blast.cgi>) analysis of a DNA Data Bank of Japan ([www.ddbj.nig.ac.jp](http://www.ddbj.nig.ac.jp)).

Accurately identifying the *Diphyllobothrium* spp. isolated from case-patient 12 on the basis of morphologic features alone was difficult (Figure 1, panel A). In Figure 1, panels B–E show the sagittal sections of the proglottids from case-patients 16–19. The angle formed by the cirrus sac and the anterior–posterior axis of the proglottids was

used as a criterion for differentiating *D. latum* from *D. nihonkaiense* (1), even though this criterion is not considered definitive: the angle is usually horizontal in *D. latum*, but oblique in *D. nihonkaiense*. Nonetheless, in this study, on the basis of morphologic criteria, tapeworms from case-patients 16, 17, and 19 were identified as *D. latum* (Figure 1, panels B, C, and E) and the tapeworm found in case-patient 18 was identified as *D. nihonkaiense* (Figure 1, panel D).

Phylogenetic trees based on the complete *cox1* nucleotide sequences showed the same topologies in maximum likelihood and Bayesian inference analyses, implying that the 3 isolates from persons in China (case-patients 17–19; GenBank accession numbers AB684621–AB684623) are *D. nihonkaiense* (Figure 2). The 2 isolates (AB684625 and AB684624) from case-patients 12 and 16, respectively, were excluded from the analysis because they produced smaller PCR products, but they were identified as *D. nihonkaiense* on the basis of their 99%–100% sequence identity to *D. nihonkaiense*.

The 5 *Diphyllobothrium* spp. tapeworms examined in this study were previously identified as *D. latum* on the basis of morphologic characteristics, as were 3 of the 5 when we re-examined their morphologic characteristics. However, the 5 etiologic agents were confirmed as *D. nihonkaiense*

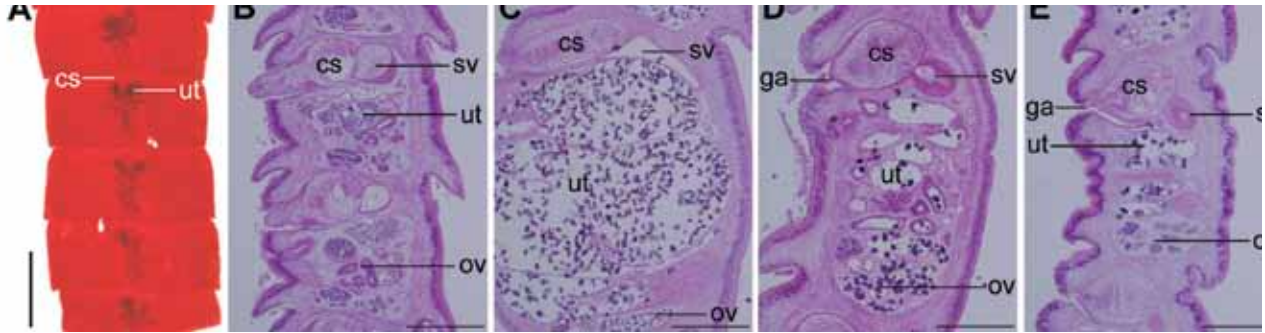

Figure 1. Diphyllobothriid samples examined in the present study, China, 2008–2012. A) Proglottids stained with acetic acid–carmine from case-patient 12. B–E) Sagittal sections of proglottids stained with hematoxylin–eosin from case-patients 16–19. cs, cirrus sac; ut, uterus; sv, seminal vesicle; ov, ovary; ga, genital atrium. Scale bar in panel A represents 2 mm; scale bars in panels B–E represent 500  $\mu$ m.

by molecular analysis. This discrepancy in the identity of these agents may be attributed to the morphologic similarities between the species and the century-long confusion between the parasite *D. latum* and the parasite that caused human diphyllbothriosis associated with the consumption of Pacific salmon in Japan (1–3). Diphyllbothriosis caused by *D. nihonkaiense* has also been reported in South Korea (8) and in the Far Eastern Federal District of Russia (9) and is considered to be autochthonous and linked to the consumption of wild Pacific salmon in these regions. Therefore, some cases of diphyllbothriosis reported in mainland China were probably caused by infections with *D. nihonkaiense*; case-patient 12 (13) in this study is considered to have had such a case. However, a recent report stating that the causative species of 2 diphyllbothriosis cases in northeastern China was *D. latum*, which suggests that *D. latum* is also indigenous to mainland China (14).

## Conclusions

We confirmed human diphyllbothriosis caused by *D. nihonkaiense* in mainland China by using a mitochondrial DNA marker. Reassessment of a case in Harbin revealed that some, if not all, of the autochthonous diphyllbothriosis cases were likely initially misdiagnosed as *D. latum* infection because of morphologic similarities between *D. nihonkaiense* and *D. latum* tapeworms. Consequently, molecular analysis is indispensable not only for avoiding diagnostic confusion among *Diphyllobothrium* spp., but also for facilitating the acquisition of reliable epidemiologic and epizootic information and improving clinical relevance and preventive controls for diphyllbothriosis.

Information on diphyllbothriosis and warnings of the potential risks associated with infection by its local species should be disseminated to food handlers, restaurant owners, physicians, and consumers. Because

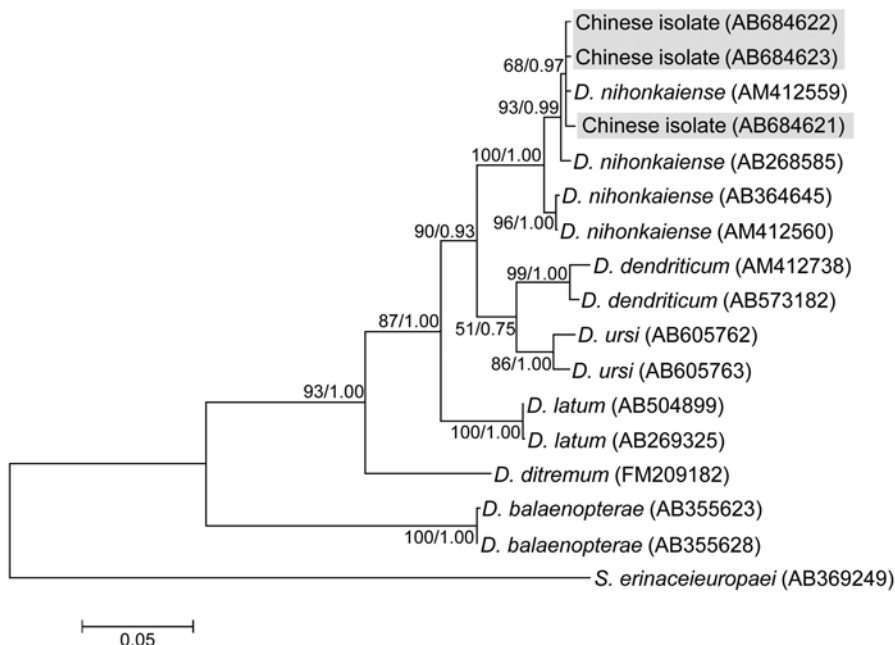

Figure 2. Phylogenetic tree constructed by using the maximum likelihood algorithm (Kimura's 2-parameter model) on the basis of the complete *cox1* sequences of isolates from *Diphyllobothrium* species found in persons in China and related *Diphyllobothrium* species. Numbers at nodes are bootstrap values (1,000 replicates) and posterior probabilities (10<sup>6</sup> generations) for maximum likelihood and Bayesian inference, respectively. *Spirometra erinaceieuropaei* was used as an outgroup. Scale bar indicates the number of base substitutions per site.

we cannot determine with certainty whether previous diphyllorhynchosis cases in mainland China were caused by *D. latum* or *D. nihonkaiense*, identification of *Diphyllorhynchium* spp. should be performed with care. In addition, studies on the distribution and sources of infection of *D. latum* and *D. nihonkaiense* on mainland China should be undertaken.

Clinical studies were financially supported by the Parasitic Disease Control Program of the National Institute for Parasitic Diseases, the Chinese Center for Disease Control and Prevention, and the Department of Parasitology at Harbin Medical University, China. The histologic and molecular aspects of the study were supported in part by the Asian Laboratory Network Construction with the National Institute of Infectious Diseases, Tokyo, Japan of the Ministry of Health, Labour and Welfare, Japan, and a Grant-in-Aid for Scientific Research from the Japan Society for the Promotion of Science to HY (23406010).

Dr Chen is a professor at the National Institute for Parasitic Diseases in the Chinese Center for Disease Control and Prevention in Shanghai, China. Her research interests include parasite biology and immunodiagnosis of parasitic diseases.

## References

1. Kamo H. Guide to identification of diphyllorhynchid cestodes (ed., K. Hirai). 1999. Gendai Kikaku: Tokyo, Japan; 1999. [in Japanese].
2. Dick TA, Nelson PA, Choudhury A. Diphyllorhynchosis: update on human cases, foci, patterns and sources of human infections and future considerations. *Southeast Asian J Trop Med Public Health*. 2001;32(Suppl 2):59–76.
3. Yamane Y, Shiwaku K. *Diphyllorhynchium nihonkaiense* and other marine-origin cestodes. In: Otsuru M, Kamegai S, Hayashi S, editors. *Progress of medical parasitology in Japan*, vol. 8. Tokyo (Japan): Meguro Parasitological Museum; 2003. p. 245–59.
4. Arizono N, Yamada M, Nakamura-Uchiyama F, Ohnishi K. Diphyllorhynchosis associated with eating raw Pacific salmon. *Emerg Infect Dis*. 2009;15:866–70. <http://dx.doi.org/10.3201/eid1506.090132>
5. Scholz T, Garcia HH, Kuchta R, Wicht B. Update on the human broad tapeworm (genus *Diphyllorhynchium*), including clinical relevance. *Clin Microbiol Rev*. 2009;22:146–60. <http://dx.doi.org/10.1128/CMR.00033-08>
6. Yéra H, Estran C, Delaunay P, Gari-Toussaint M, Dupoy-Camet J, Marty P. Putative *Diphyllorhynchium nihonkaiense* acquired from a Pacific salmon (*Oncorhynchus keta*) eaten in France: genomic identification and case report. *Parasitol Int*. 2006;55:45–9. <http://dx.doi.org/10.1016/j.parint.2005.09.004>
7. Yamasaki H, Kuramochi T. A case of *Diphyllorhynchium nihonkaiense* infection possibly linked to salmon consumption in New Zealand. *Parasitol Res*. 2009;105:583–6. <http://dx.doi.org/10.1007/s00436-009-1468-z>
8. Jeon HK, Kim KH, Huh S, Chai JY, Min DY, Rim HJ, et al. Morphologic and genetic identification of *Diphyllorhynchium nihonkaiense* in Korea. *Korean J Parasitol*. 2009;47:369–75. <http://dx.doi.org/10.3347/kjp.2009.47.4.369>
9. Arizono N, Shedko M, Yamada M, Uchikawa R, Tegoshi T, Takeda K, et al. Mitochondrial DNA divergence in populations of the tapeworm *Diphyllorhynchium nihonkaiense* and its phylogenetic relationship with *Diphyllorhynchium klebanovskii*. *Parasitol Int*. 2009;58:22–8. <http://dx.doi.org/10.1016/j.parint.2008.09.001>
10. Wicht B, Scholz T, Kuchta R. First record of human infection with the tapeworm *Diphyllorhynchium nihonkaiense* in North America. *Am J Trop Med Hyg*. 2008;78:235–8.
11. Wu GL. Cestodes. In: *Human parasitology*, 3rd ed. Beijing: Peoples Medical Publishing House; 2005. p. 582–6. [in Chinese].
12. Chen BJ, Li LS, Ling JX, Lin YS, Li YR. A case of human diphyllorhynchosis after eating *Plecoglossus altivelis* [in Chinese]. *Journal of Tropical Diseases and Parasitology*. 2005;3:136.
13. Li YH, Wen JS, Shu J, Zhang WZ. A human case caused by *Diphyllorhynchium latum* in Heilongjiang Province [in Chinese]. *Chinese Journal of Parasitology and Parasitic Diseases*. 2009;27:296, 302.
14. Guo AJ, Liu K, Gong W, Luo XN, Yan HB, Zhao SB, et al. Molecular identification of *Diphyllorhynchium latum* and a brief review of diphyllorhynchosis in China. *Acta Parasitol*. 2012;57:293–6. <http://dx.doi.org/10.2478/s11686-012-0036-3>
15. Li H, Chen SH, Zhang YN, Ai L, Chen JX. A human case report of *Diphyllorhynchium latum* at Shanghai, China. *Journal of Animal and Veterinary Advances*. 2012;11:3073–5. <http://dx.doi.org/10.3923/javaa.2012.3073.3075>

Address for correspondence: Hiroshi Yamasaki, Toyama 1-23-1, Shinjuku-ku, Tokyo 162-8640, Japan; email: hyamasak@niid.go.jp

## The Public Health Image Library (PHIL)



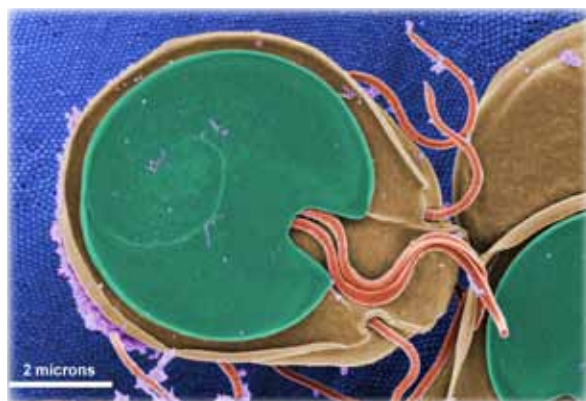

The Public Health Image Library (PHIL), Centers for Disease Control and Prevention, contains thousands of public health-related images, including high-resolution (print quality) photographs, illustrations, and videos.

PHIL collections illustrate current events and articles, supply visual content for health promotion brochures, document the effects of disease, and enhance instructional media.

PHIL Images, accessible to PC and Macintosh users, are in the public domain and available without charge.

Visit PHIL at <http://phil.cdc.gov/phil>